GI TRACT ANATOMY



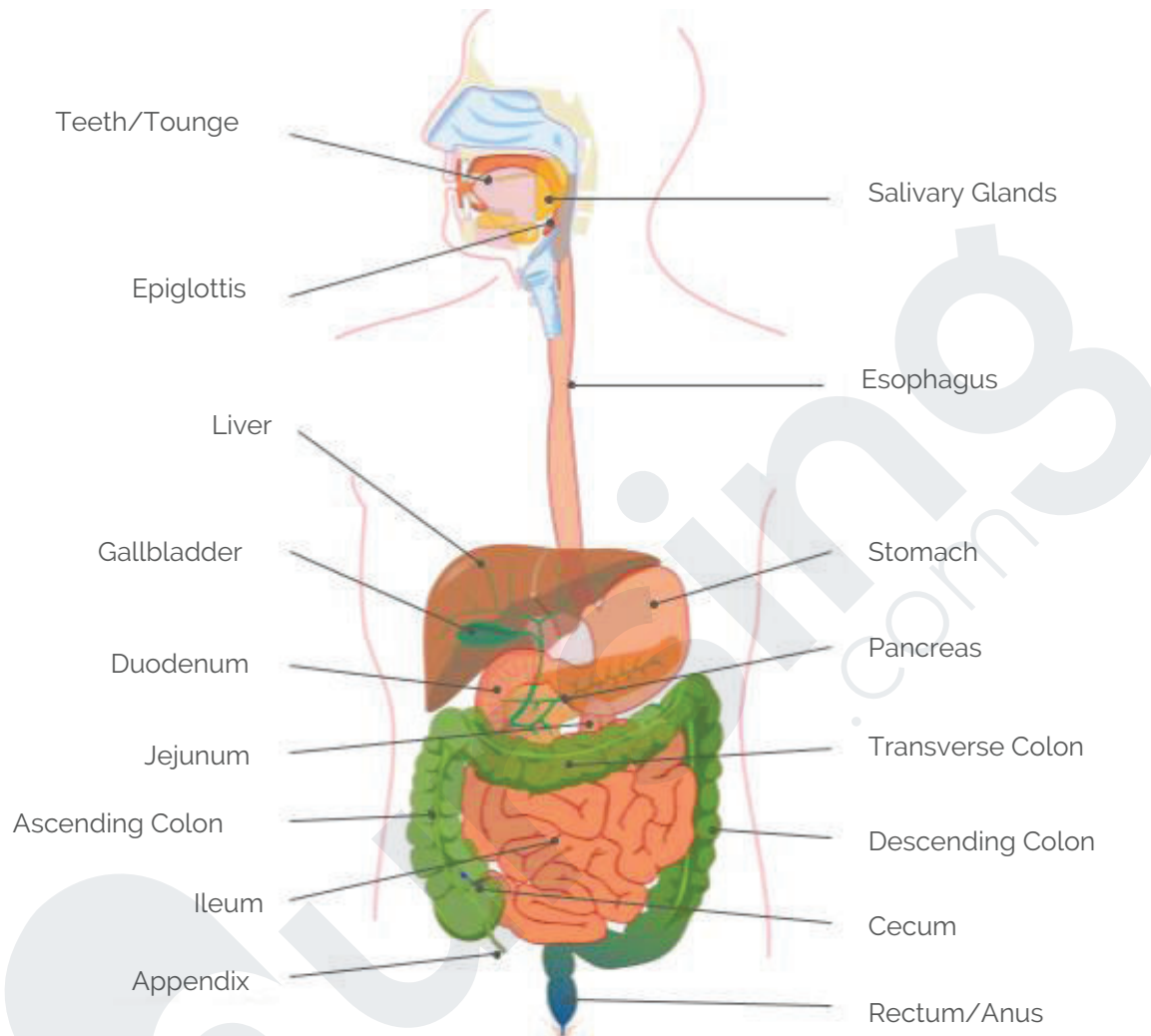

Digestive Tract

Mouth → Esophagus → Stomach → Small Intestine → Large Intestine

Ancillary Organs: Liver, Gallbladder, Pancreas